# **CLINICAL EXAMINATION OF** PARKINSON'S DISEASE Amaal AlDakheel, MD

Consultant, Movement Disorders Director, Movement Disorders Program King Faisal Specialist Hospital & Research Centre Riyadh, Saudi Arabia AldakheelAmaal@gmail.com

### **Disclosures**



None

## **Learning Objectives**



- Identify the phenotypic spectrum of parkinsonism
- Illustrate the clinical phenotype of Parkinson's disease
- Demonstrate clinical techniques for examining patients with Parkinson's disease
- Describe the clinical clues useful in the diagnosis of Atypical Parkinsonism



## The Etiology of Parkinsonism

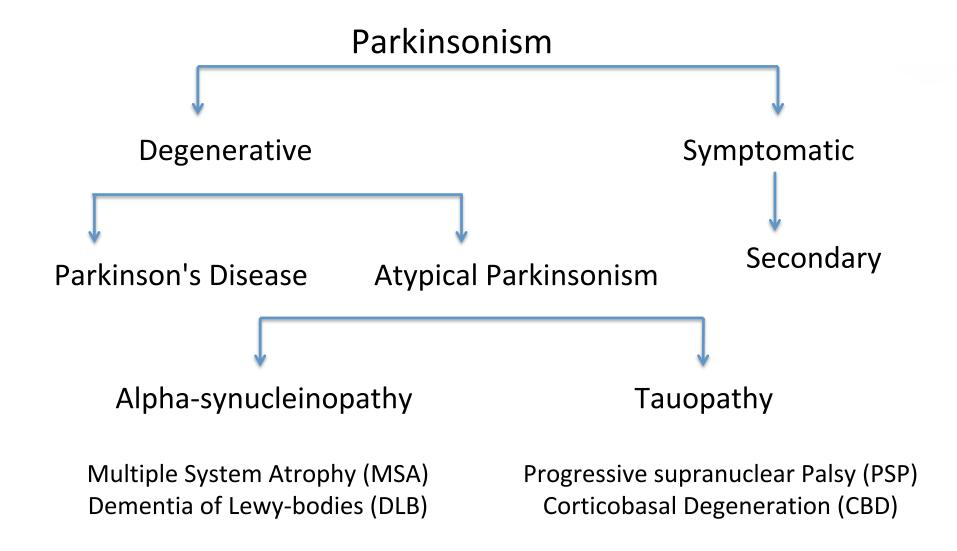

### **Parkinsonism**



Parkinsonism is a clinical diagnosis

- Parkinsonism remains defined as <u>bradykinesia</u> plus rigidity and rest tremors or both
- Bradykinesia
  - decrement in speed or amplitude is required

## Bradykinesia



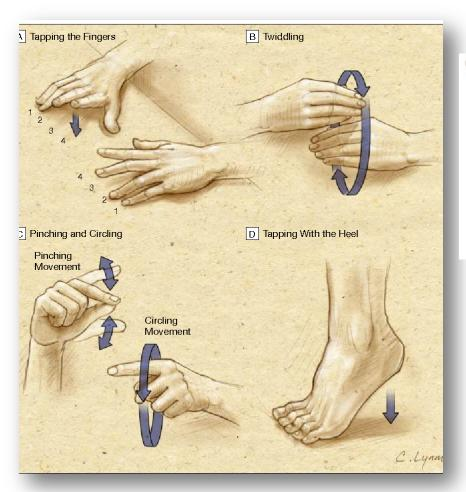

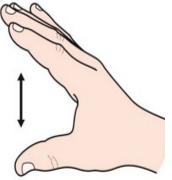

Look for a Decrement of ( speed and amplitude)



#### **Tremor**

#### **Rest Tremor**



Rest means **REST!** 

1- No muscular activity

2-No Gravity

Re- Emerging-Phenomenon

Video

Parkinsonian Tremor

#### **Action Tremor**

Kinetic

**Tremor** 

**Postural Tremor** 

Maintaining

a position against gravity

During voluntary actions

Essential/ **Dystonic** Tremor

Intention **Tremor** 

Increased amplitude when approaching goal

Cerebellar Tremor

## Rigidity



- Velocity-independent hypertonia often with cogwheel phenomenon
  - Involving 2 joints
- Differential diagnosis:
  - Spasticity: velocity-dependent, flexors more involved than extensors
  - Paratonia: inconsistent, distractible "Gegenhalten"







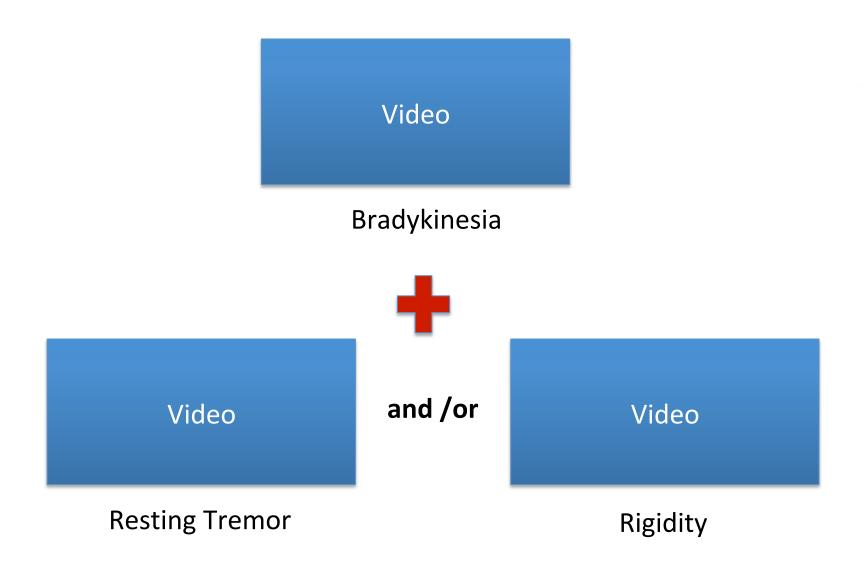

### **General Examination**



The face can give you a clue

#### Video

In PD-Face lacks expressive mobility (hypomimia) Reduced blinking, 2-10 per min Hypophonia and monotonous speech



"Procerus sign"
Astonished look of the PSP patients

### **Gait Examination**

In clinical examination, try to avoid cueing

Video

Video

Video

Reduced Arm swing

Festination of gait

Freezing of gait











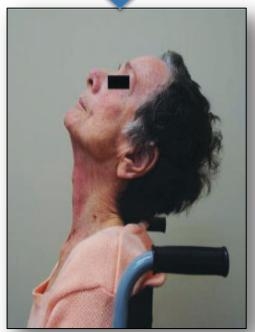



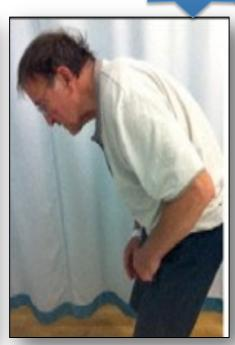



Retrocollis

Anterocollis

Camptocormia

Pisa-Syndrome



### **Axial Symptoms- Postural instability**

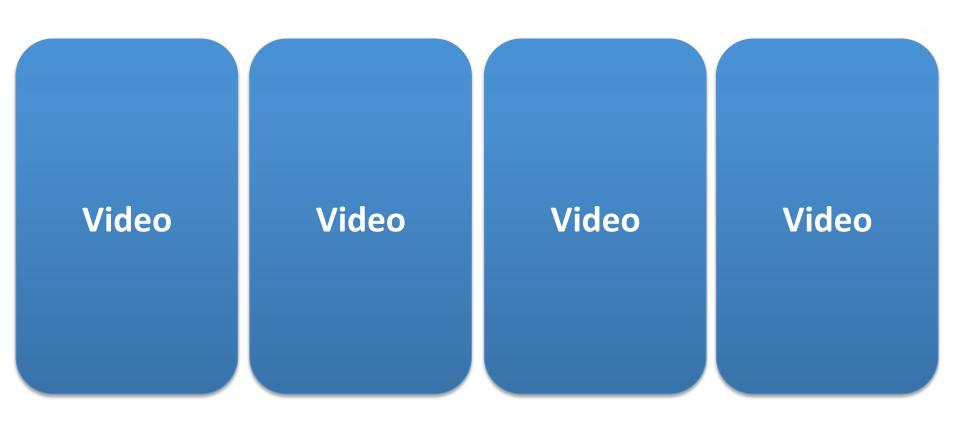

Postural stability in Pull-test

Postural instability in Pull-test

Spontaneous Postural instability in Pull-test





- Don't forget to look for:
  - Cerebellar Signs
  - Postural blood Pressure
  - Cognitive examination ( MoCA)

### **Key Message**



- Bradykinesia, resting tremor, rigidity and postural instability detection are the main clinical signs of Parkinson's Disease
- Clinical signs can vary during the clinical examination
- Recognizing the red flags for atypical Parkinsonism is crucial





#### References:

- 1. Papapetropoulos et al, Anterocollis: clinical features and treatment options, Med Sci Monit. 2008
- 2. Doherty et al, Postural deformities in Parkinson's disease, The lancet 2011
- 3. Principles and Practice of Movement Disorders, Stanley Fahn, 2007
- 4. Case Studies in Movement Disorders: Common and Uncommon Presentations Roberto Erro, Kailash Bhatia, Maria Stamelou, 2017
- 5. Movement Disorders , Ray L. Watts, David G. Standaert, 2011